PRESENTATION:

90 year old male presents to BRH via HCFR at 20:59 with RT sided weakness, RT facial droop, Gaze, with full RT sided hemi neglect. Initial NIHSS was 38. TLKW witnessed at 20:31. Hyperdense MCA sign seen on CT with ASPECT score 10. LVO Alert called at 21:23. IV Alteplase given at 21:35.

PROCEDURAL DESCRIPTION:

Clot Location: Left MCA M1 Pre-Intervention flow: TICI 0 Procedure: Patient in NIR at 22:08. Groin puncture at 22:30. Reperfusion of LMCA at 22:44.

CASE CONCLUSION:

Door to Alteplase: 36 mins Door to Groin: 91 mins Access to Revascularization: 14 mins Post Intervention Flow: TICI 3 Post NIHSS: 2 on 12/21/19

ARRIVAL:

20:59

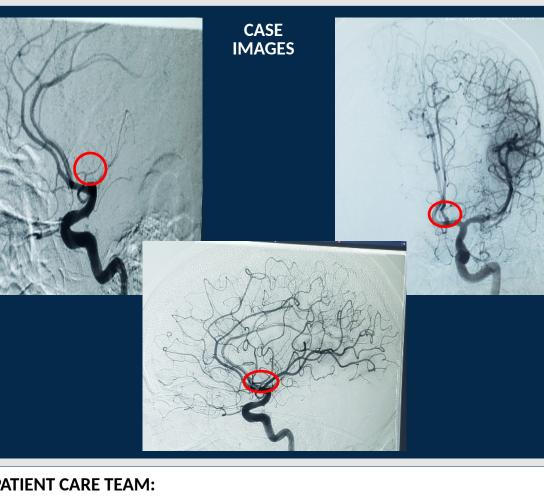

PATIENT CARE TEAM:

ED Physician: Dr. Vega Neurologist: Dr. Khan EMS: HCFR Station 7 / B

ED: Beth Sara, Logan IR Team: Dr. Whisenant Brett, Crystal, Heather, Larita

ONSET: 20:31

PATIENT CASE REPORT Acute Ischemic Stroke Follow-up

NIR START: 22:30

REVASC: 22:44

TICI : 3

119 Oakfield Drive, Brandon FL 33511 : 813-916-0753



Brandon Regional Hospital