## PRESENTATION:

73 year old male presents to BRH via HCFR at 11:06 with aphasia, neglect and RT hemiplegia, NIHSS 19. Patient was treated with IV TPA with in 32 mins of arrival. Clinical suspicion for LVO based on cortical symptom. CTA/CTP obtained showing LT MCA M1 occlusion with large penumbra. Code ELVO activated, patient taken to NIR suite for mechanical thrombectomy. Pre morbid MRS- 0

## PROCEDURAL DESCRIPTION:

Clot Location: LMCA M1 Pre-Intervention flow: TICI 0

Procedure: Patient in NIR at 12:12. Intubated & prepped. Puncture at 12:31. Reperfusion of Left cerebral hemisphere at 12:49. Door to Revasc- 103 mins

## **CASE CONCLUSION:**

Puncture to Revascularization: 18 mins

Post Intervention Flow: TICI 3 Post Procedure NIHSS: 1 24 NIHSS: 0—MRS: 0

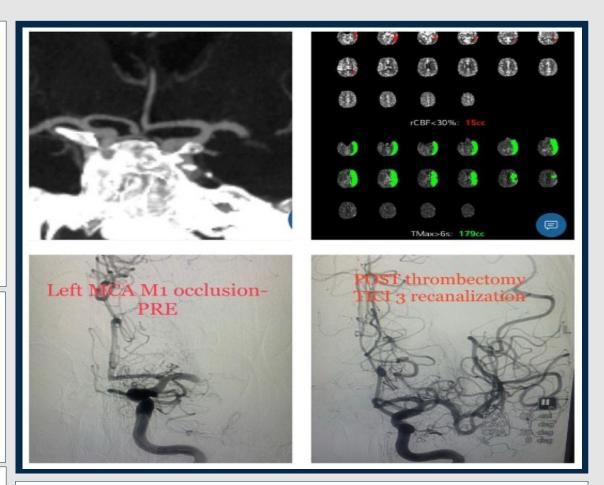

## PATIENT CARE TEAM: HCFR-R7 C

ED Physician: Dr. Jones, Dr. Romero ED RN: Kayla CT: Keisha Neurologist: Dr. Decastro Neuro Interventionalist: Dr. Whisenant

IR Team: Tonya, Chris, Heather, Heidi — Anesthesia

ONSET: 09:00

ARRIVAL: 11:06

NIR START: 12:12 REVASC: 12:49

**TICI: 3** 

